

CASE REPORT

Inflammatory Myofibroblastic Tumor: A Rare Tumor in the Tongue

¹Bajarang P Sah, ²Sudeep Mishra, ³Sachin L Shilpakar, ⁴Dillu R Kandel

ABSTRACT

Inflammatory myofibroblastic tumor (IMT) consists of myofibroblastic and inflammatory cell infiltration in the tissues. Recurrence and malignant transformation rate of this tumor is very unusual and regarded as benign fibroinflammatory disease. The etiological factor of this tumor is unknown but infection, trauma, and immunologic factors are blamed.

In this case report, we report a 30-year-old woman with a proliferative mass on her right side of tongue, which was diagnosed as "IMT." Inflammatory myofibroblastic tumor is very rarely found on tongue. This type of tumor may be misdiagnosed as malignant tumor because of its diagnostic difficulties. Wide local excision of tumor was done for an adequate treatment.

Conclusion: Clinical as well as radiological behavior of IMT is aggressive, so it may be misdiagnosed as malignant tumor. Therefore, its accurate diagnosis is vital to prevent unnecessary radical resection.

Keywords: Malignant tumor of tongue, Myofibroblastic tumor, Pseudotumor of tongue.

How to cite this article: Sah BP, Mishra S, Shilpakar SL, Kandel DR. Inflammatory Myofibroblastic Tumor: A Rare Tumor in the Tongue. *Int J Head Neck Surg* 2017;8(3):128-130.

Source of support: Nil

Conflict of interest: None

INTRODUCTION

Inflammatory myofibroblastic tumor consists of myofibroblastic and inflammatory cell infiltration in the tissues.

Recurrence and malignant transformation rate of this tumor are very unusual and regarded as benign fibroinflammatory disease. The etiological factor of this tumor is unknown but infection, trauma, and immunologic factors are being accused.¹ Inflammatory myofibroblastic tumor is rarely found in head and neck region, although it is found anywhere in the body and is common in the abdominal cavity and extremities.² We report a case of IMT of the tongue which is extremely rare.

CASE REPORT

A 30-year-old woman presented to the ear, nose and throat outpatient department with painless mass on the right half of tongue for a period of 12 months which was associated with difficulty in speaking and chewing food. Oral examination revealed an approximately 6 cm × 3 cm sized, firm, and nontender mass at the right side of anterior two-thirds of tongue extending medially to midline with well-defined margin and ulceroproliferative growth at tongue lateral border (Fig. 1).

There was no clinically palpable lymphadenopathy in head and neck region and the other clinical examination was normal. Magnetic resonance imaging (MRI) scan (T2-weighted and short inversion time inversion recovery image) showed an approximately 52 × 29 × 29 mm³ sized, irregular-shaped, heterogeneously hyperintense lesion with lobulated margin at anterior two-thirds of tongue lying predominantly on the right side of midline and extending into left side of tongue at anterior one-third region which appear hypointense on T1-weighted images (Fig. 2). Initially, the incisional biopsy was done from the lesion.

The histopathological examination showed sub-epithelial predominantly spindle to oval cells loosely arranged in hyalinized stroma admixed with prominent inflammatory cells comprising predominantly plasma cell, lymphocytes, and eosinophils, few mitotic figures with foci of sclerosed area and dilated and congested blood vessels, features suggestive of IMT (inflammatory

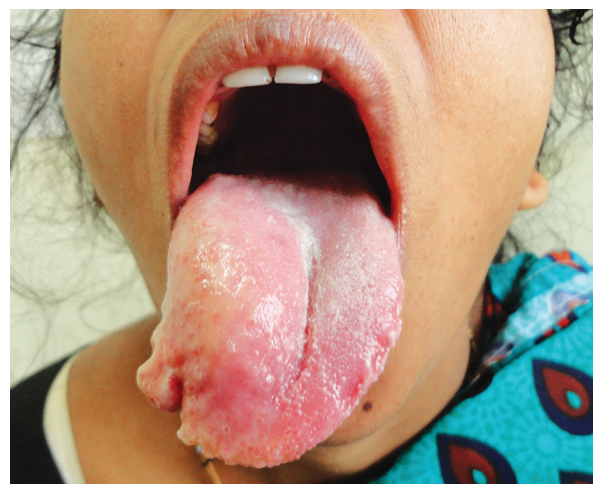

Fig. 1: Clinical photograph showing the lesion

¹Associate Professor, ²⁻⁴Assistant Professor

¹⁻⁴Department of Otolaryngology, Head and Neck Surgery, B.P. Koirala Institute of Health Science, Dharan, Nepal

Corresponding Author: Bajarang P Sah, Associate Professor Department of Otolaryngology, Head and Neck Surgery, B.P. Koirala Institute of Health Science, Dharan, Nepal, Phone: +9779842030356, e-mail: bpsahent@gmail.com



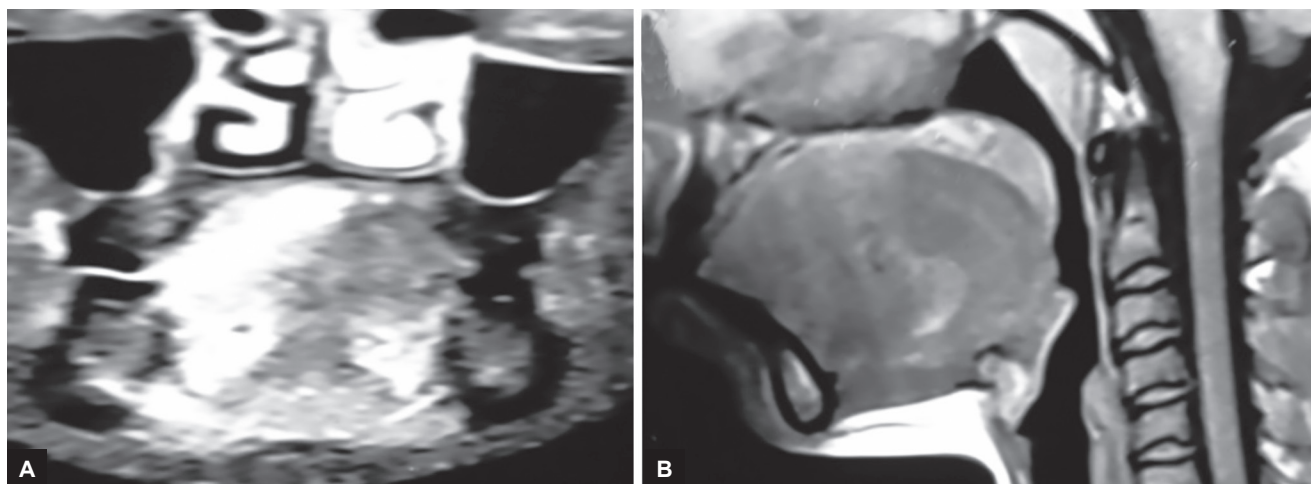

Figs 2A and B: A coronal and sagittal MRI scan of oral cavity showing the lesion of the tongue

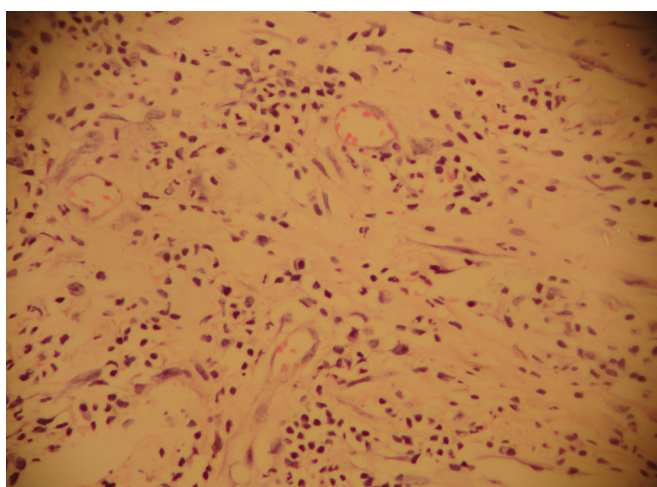

Fig. 3: Histological section showing a proliferation of spindle cells admixed with numerous chronic inflammatory cells (neutrophils, lymphocytes, macrophages, and plasma cells) in a fibrous and myxoid background (hematoxylin and eosin)



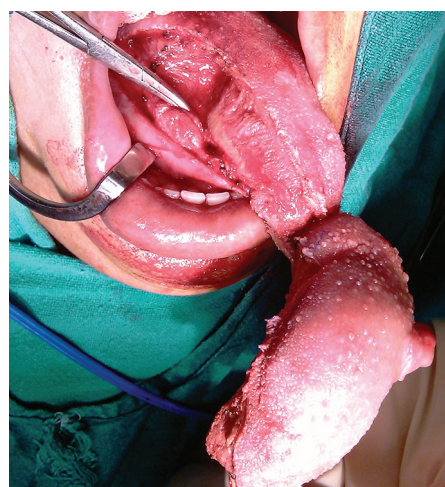

Fig. 4: Intraoperative photograph of the lesion

pseudotumor) (Fig. 3). Patient was managed with wide local excision of tumor with primary repair under general anesthesia (Fig. 4).

The surgically resected tumor was sent for histopathological examination. Again, the diagnosis of IMT was confirmed and the tumor was shown to have free margins. In 2 years follow-up, the patient is doing well and satisfied. There was no evidence of recurrence (Fig. 5).

DISCUSSION

Inflammatory myofibroblastic tumor of tongue is extremely rare constituted by a proliferation of myofibroblasts together with inflammatory cells intermingled within collagen fibers. Historically, this tumor is known by several names, such as plasma cell granulomas, inflammatory pseudotumor, and inflammatory myohistiocytic proliferation.³ Inflammatory myofibroblastic

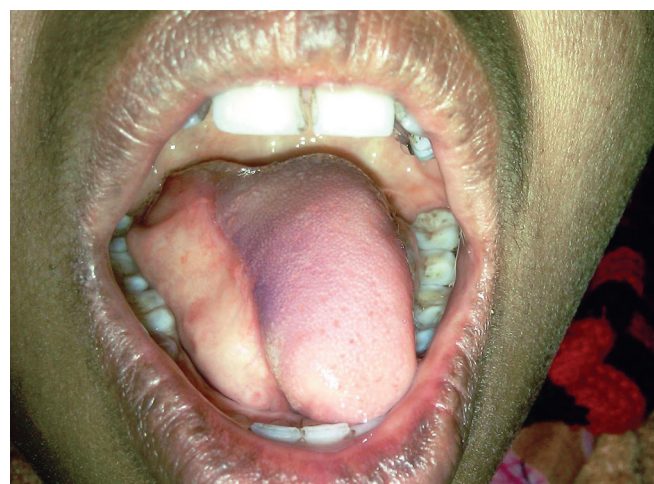

Fig. 5: The outcome after 1 year follow-up

tumor is rarely found in head and neck region, though it is found anywhere in the body and is commonly used to be found in the abdominal cavity and extremities.² Inflammatory myofibroblastic tumor may occur at any

age group but commonly occurs in the lung of young adults and children.⁴

This tumor very rarely occurred in the oral cavity. In a recent review of the literature, only 15 cases were reported by Brooks et al⁵ in the various location of oral cavity. The common area of involvement in oral cavity is cheek and the mandible.⁶ In our recent search of IMT, we have encountered very few cases located on the tongue⁷⁻⁹ as the case herein presented.

Various pathogenic factors have been accused for the causes of the IMT. However, its cause remains unclear. It is hypothesized that stimulation of an inflammatory response with proliferation of reactive tissue myofibroblasts participation is repeated trauma or chronic irritation. According to this, oral IMT may be followed by repeated trauma to oral mucosal trauma.¹⁰ Oral IMT does not have any systemic manifestation like visceral counterpart.⁶

Histologically, IMT consists of myofibroblastic cells in a collagenous stroma admixed with inflammatory cells, predominantly plasma cell and lymphocytes.¹¹ Diagnostic difficulty always exists due to relative proportion of myofibroblastic and inflammatory component, which may be confused with the reactive process of sarcomatous changes.

Immunohistochemistry is important for the final diagnosis and the spindle cells are usually positive for vimentin, desmin, muscle-specific actin, and smooth-muscle actin (SMA).^{5,11} The tongue IMTs which we have reported having vascular and myxoid histological pattern and spindle cells were highly positive for vimentin and SMA.

Oral cavity IMT used to be treated as benign lesion with very good result.⁵ Wide local excision of the tumor has showed excellent outcome without any recurrence. Steroid therapy, radiotherapy, curettage, and chemotherapy are the different modalities of treatment found in the literature with variable outcome.

Frequent follow up is mandatory as a cancer patient due to early detection of the tumor those truly behave like malignant lesion. Very few cases were reported as a spontaneous regression of IMT.^{5,11} This case was also treated with wide local excision with primary repair with excellent outcome. In 1 year follow-up, the patient is doing well and satisfied without any evidence of recurrence.

CONCLUSION

Clinical as well as radiological behaviors of IMT are aggressive, so it may be misdiagnosed as malignant tumor. Therefore, its accurate diagnosis is vital to prevent unnecessary radical resection.

REFERENCES

1. Saab ST, Hornick JL, Fletcher CD, Olson SJ, Coffin CM. IgG4 plasma cells in inflammatory myofibroblastic tumor: inflammatory marker or pathogenic link. *Mod Pathol* 2011 Apr;24(4):606-612.
2. Pettinato G, Manivel JC, De Rosa N, Dehner LP. Inflammatory myofibroblastic tumor (plasma cell granuloma). Clinicopathologic study of 20 cases with immunohistochemical and ultrastructural observations. *Am J Clin Pathol* 1990 Nov;94(5):538-546.
3. Ishihara M, Izumoto S, Iwatsuki K, Yoshimine T. Immunohistochemical study of multiple inflammatory pseudotumors with both brain and spinal cord involvement. *Neurol Med Chir (Tokyo)* 2010;50(3):246-250.
4. Lizarbe MO, Olascoaga JH, García ER, Castiella TM, de Ilurdoz Uranga María MS, Garicano JM. Paediatric myofibroblastic tumours. A presentation of three cases. *An Pediatr (Barc)* 2009 Oct;71(4):331-335.
5. Brooks JK, Nikitakis NG, Frankel BF, Papadimitriou JC, Sauk JJ. Oral inflammatory myofibroblastic tumor demonstrating ALK, p53, MDM2, CDK4, pRb and Ki-67 immunoreactivity in an elderly patient. *Oral Surg Oral Med Oral Pathol Oral Radiol Endod* 2005 Jun;99(6):716-726.
6. Shek AW, Wu PC, Samman N. Inflammatory pseudotumor of the mouth and maxilla. *J Clin Pathol* 1996 Feb;49(2):164-167.
7. Soares J, Nunes JF, Sacadura J. Plasma cell granuloma of the tongue. Report of a case. *Histol Histopathol* 1987 Apr;2(2):199-201.
8. Gleizal A, Ranchere-Vince D, Abou-Chebel N, Nimeskern N, Béziat JL. Inflammatory myofibroblastic pseudotumor of the tongue. *Rev Stomatol Chir Maxillofac* 2005 Nov;106(5):304-307.
9. Pankaj C, Uma C. How to manage oral inflammatory myofibroblastic tumor (inflammatory pseudotumor)? *Oral Dis* 2001 Sep;7(5):315-316.
10. Zellers RA, Bickett WJ, Parker MG. Post traumatic spindle cell nodule of the buccal mucosa. Report of a case. *Oral Surg Oral Med Oral Pathol* 1992 Aug;74(2):212-215.
11. Coffin CM, Fletcher JA. Inflammatory myofibroblastic tumor. In: Fletcher CD, Unni KK, Mertens F, editors. *World Health Organization classification of tumours. Pathology and genetics of tumors of soft tissue and bone*. Lyon: IARC Press; 2002. pp. 91-93.